# Journal of Dentistry and Oral Care



Case Report Open Access

# **Elongation of the Styloid Process, Dental Implications: Literature Review and Presentation of 5 Clinical Cases**

Sofía Caraballo Meza1\*, Carmen Julia Rovira Ortiz2, Antonio Díaz Caballero3

<sup>1</sup>Researcher, Department of Periodontology, University of Cartagena, Colombia

\*Corresponding author: Sofia Caraballo Meza, Researcher, Department of Periodontology, University of Cartagena, Colombia, USA, E-mail: scaraballom@unicartagena.edu.co

## **Abstract**

The styloid process is a thin, long and cylindrical bone projection from the lower surface of the temporal bone, from the junction of the petrous and tympanic parts below the external auditory meatus and just anterior to the mastoid process, measuring 2 to 2.5 cm. It is normally located between the internal and external carotid arteries. It allows the insertion of the stylopharyngeus, stylohyoid and styloglossus muscles, as well as the stylomandibular and stylohyoid ligaments. In cases where the styloid processes are elongated, they can be observed through X-ray examinations, such as lateral and anterior-posterior skull radiographs. In the literature, the panoramic radiography is defined as the most used to diagnose diseases or conditions associated with an elongated process. With this work, 5 cases of elongated styloid processes, the use of panoramic radiography for its diagnosis and its possible dental implications are reported.

Received date: November 15, 2015 Accepted date: August 31, 2016 Published date: September 06, 2016

**Citation:** Sofia, C.M., et al. Elongation of the Styloid Process, Dental Implications. Literature Review and Presentation of 5 Clinical Cases. (2016) J Dent Oral Care 2(2): 63-65.

**DOI:** 10.15436/2379-1705.16.0634

Keywords: Styloid process; Panoramic radiography (Mesh)

## Introduction

The assembly formed by the styloid process, stylohyoid ligament and the lesser horn of the hyoid bone, corresponds to the stylohyoid complex, which have their embryonic origin in the cartilage of the second pharyngeal arch or hyoid arch (Reichert cartilage). With the intrauterine development, the central part of the cartilage of Reichert is resorbed, leaving a cranial part (styloid process) and a caudal part (lesser horn of the hyoid); from the third month of intrauterine life, it differentiates in five parts: tympanohyal, stylohyal, ceratohyal and basohyal. Besides, said cartilage also calcifies in two parts: the proximal (tympanohyal) and distal (stylohyal). The first part is completed at birth, and the second in the late teens. The tympanohyal and stylohyal cartilages form the styloid process.

The bony prominence known as styloid process is a thin, long and cylindrical bone projection from the lower surface of the temporal bone, from the junction of the petrous and tympanic parts below the external auditory meatus and just anterior to the mastoid process, measuring 2 to 2.5 cm. It is normally located between the internal and external carotid arteries and it is connected to three muscles (stylopharyngeus, stylohyoid and styloglossus) and two ligaments (stylohyoid and stylomandibular). Vital anatomic structures are located neighboring the stylohyoid complex. Medially, the internal carotid artery, internal jugular vein and accessory, glossopharyngeal, hypoglossal and vagus nerves. Medial to the tip of the process is located the superior pharyngeal constrictor muscle and the pharyngeal-basilar fascia, adjacent to the tonsillar fossa. Laterally the external carotid artery, then the facial nerve emerging from the stylomastoid foramen, and passing through the parotid gland<sup>[1-3]</sup>.

In cases where the styloid processes are elongated, they can be observed through X-ray examinations, such as lateral



**Copyrights:** © 2016 Sofia, C.M. This is an Open access article distributed under the terms of Creative Commons Attribution 4.0 International License.

<sup>&</sup>lt;sup>2</sup>Dentist Periodontology, Department of Periodontology, University of Cartagena, Colombia

<sup>&</sup>lt;sup>3</sup>Doctor of Biomedical Sciences, Department of Periodontology, University of Cartagena, Colombia



and Antero-posterior skull radiographs and the panoramic radiograph, being this one the most used<sup>[3]</sup>.

Eagle<sup>[4]</sup> in 1937 affirms that the normal length of the styloid process is approximately 25 mm, therefore, any length over that size would be considered elongated. However, some authors consider the styloid process elongated if the length is greater than 30 mm<sup>[2]</sup>.

Langlais<sup>[5]</sup> in 1986 conducted a classification for elongation and calcification patterns of the stylohyoid complex, according to their radiographic appearance. Nowadays three radiographic elongation patterns are known (elongated, pseudo-jointed and segmented) and they are classified as follows:

# Type I or elongated

This calcified stylohyoid complex has a radiographic appearance characterized by an unbroken integrity of the styloid image. If a study is made by observing panoramic radiographs, a length of 25 mm is accepted as normal for styloid processes due to the magnification suffered by the majority of these. (Figure 1)

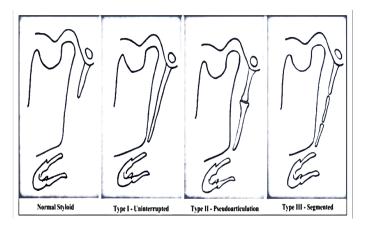

Figure 1:

## Type II or pseudo-jointed

In this type of radiographic image, the styloid process is connected to the stylomandibular ligament or the stylohyoid ligament by only one pseudo-joint, which is localized superior to the bottom edge of the mandible (tangentially). This gives the appearance of a jointed and elongated process. (Figure 1)

## Type III or segmented

This type consists of short or long portions of the styloid process that are not continuous or interrupted segments of the mineralized ligament. Whatever the case, two or more segments are visible, with interruptions either above or below the bottom edge of the mandible, or both. The appearance is of a mineralized and segmented styloid complex. (Figure 1)

## Cases

With the realization of a population study, which seeks to describe the radiographic prevalence of elongation and calcification of the stylohyoid complex in individuals who attend an oral radiology center at Cartagena, Colombia during 2015, 5 major cases of radiographic diagnoses are observed, determining a characteristic pattern of elongation of the styloid process.

#### Case 1

Female patient, 30 years old, from Cartagena, Colombia; presents an abnormal type 1 elongation pattern in the right process. (Figure 2)

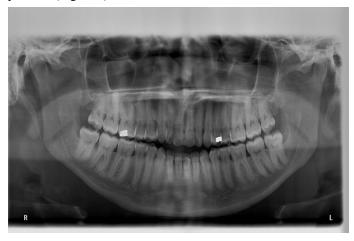

Figure 2:

## Case 2

Male patient, 64 years old, from Cartagena, Colombia; presents a bilateral type I elongation pattern. (Figure 3)

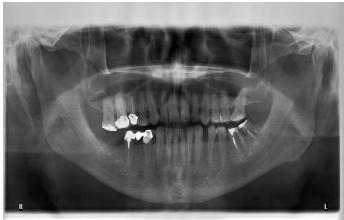

Figure 3:

## Case 3

Male patient, 56 years old, from Cartagena, Colombia; presents a bilateral type I elongation pattern. (Figure 4)

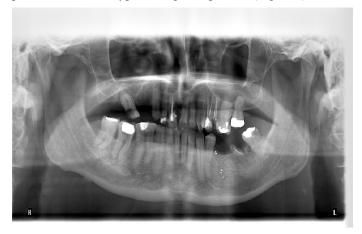

Figure 4:



## Case 4

Female patient, 39 years old, from Cartagena, Colombia; presents a bilateral type I elongation pattern. (Figure 5)

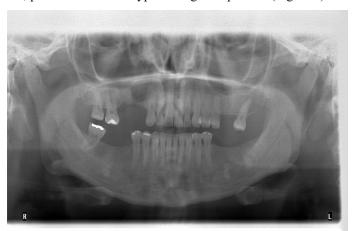

Figure 5:

## Case 5

Female patient, 28 years old, from Cartagena, Colombia; presents a type I elongation pattern in the right process and type II in the left process. (Figure 6)

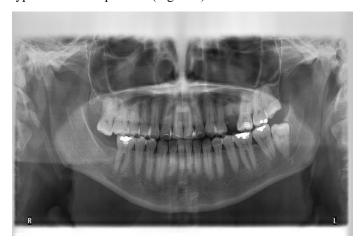

Figure 6:

# Discussion

Studies confirm that the prevalence of an elongated styloid process has great variability in the population. It is estimated that the styloid process measures from 2 to 3 cm in length. Eagle, in his original publication, found the styloid process elongated in 4% of cases. Furthermore, it has been shown that female patients are most commonly affected, corresponding to 85% of all reported cases; and the age group in which most commonly occurs is between the second and third decade of life. Similarly it is noted that between 4% and 28% of the population has elongated styloid processes, and of these, 4% show painful symptoms. When scanning laterality, the findings indicate that it is more common to find bilateral elongation (right and left), with a greater length on the right side<sup>[6]</sup>.

Elongated styloid processes can be observed through X-ray examinations, such as lateral radiographs and posterior-anterior skull radiographs, however Whaites defines the panoramic radiograph as the most used for radiographic diagnosis of the syndrome, as it is an easily made test. The normal size of the styloid process may vary considerably, with reports in the literature indicating lengths from 15 mm to 40 mm. Nevertheless, Eagle affirms that the normal length of the styloid process is approximately 25 mm, therefore any length superior to this could be considered as elongated. However, some authors consider the styloid process as elongated if its length is greater than 30 mm<sup>[1]</sup>.

Zeckler et al, establishes the importance of using a 3D CT scan of the cervical region to demonstrate the styloid process' elongation; Based on the epidemiology it is known that there is a female to male ratio of 3:1, and usually it affects patients aged between 30 and 50 years old. There is limited clinical epidemiological evidence regarding the specificity, sensitivity and predictive values of the particular symptoms suggesting the presence of a clinical syndrome or symptomatic clinical picture<sup>[7]</sup>.

## Conclusion

Regarding radiographic analysis, in dental practice are emphasized in the inspection of exclusive structures of the oral cavity, which impedes the detection of aspects that could be relevant in achieving a complete diagnosis of pathologies involving the head and neck.

The conducted investigations are varied and made in different places; however, few investigations are documented in the Colombian population so that there is a high degree of ignorance of the condition and diseases associated with elongated processes in our society.

**Acknowledgement:** We are grateful to the university of Cartagena and Coides oral radiology center for their cooperation.

## References

- 1. Buchaim, R.L., Buchaim, D.V., Shinohara, A.L., et.al. Anatomical, Clinical and Radiographic Characteristics of Styloid Syndrome (Eagle Syndrome): a Case Report. (2012) Int J MorphoL 30(2): 701-704.
- 2. Kar, I.B., Mishra, N., Raut, S., et al. Facial pain due to elongated styloid process. (2013) Contemp Clin Dent 4(2): 248-250.
- 3. Andrei, F., Motoc, A., Didilescu, A., et al. A 3D cone beam computed tomography study of the styloid process of the temporal bone. (2013) Folia Morphol (Warsz) 72(1): 29-35.
- 4. Soldati, A.B., Miguelote, C., Quero, C., et al. Eagle'ssyndrome. (2013) Arq Neuropsiquiatr 71(4): 265-266.
- 5. Machado, K., Almeida, C., Aranha, P., et al. Styloid Process Elongation and Calcification in Subjects with TMD: Clinical and Radiographic Aspects. (2012) Braz Dent J 23(4): 443-450.
- 6. Fatma, I.U., Zorlu, Y., ÖCEK, L., et al., Eagle syndrome: case report. (2013) NİSAN 25(2): 87-89.
- 7. Sharon- Rose, Z., Ariel, G.B., Gal Y. The eagle is landing: Eagle syndrome an important differential diagnosis. (2012) Br J Gen Pract 62(602): 501-502.

Ommega Online Publisher Journal of Dentistry and Oral Care Short Title : J Dent Oral Care

E-mail: dentistry@ommegaonline.com website: www.ommegaonline.org

ISSN: 2379-1705