

International Journal of Cancer and Oncology

OPEN ACCESS Int J Cancer Oncol Vol 5:2

Int J Cancer Oncol Vol 5:2

ISSN:2377-0902

Case Report DOI: 10.15436/2377-0902.19.2457

Post-Renal Acute Kidney Injury after Ureteral Obstruction Due to Signet Ring Cell Adenocarcinoma of the Bladder

Alex Pereira Ramos^{1*}, Raimundo Marcial de Brito Neto¹, Fernando de Almeida Werneck²

¹Department of Medicine, University of Vassouras, Vassouras, Rio de Janeiro, Brazil ²Pediatric Oncohematologist, Servidores do Estado (RJ) Hospital, Saúde, Rio de Janeiro, Brazil

*Corresponding author: Alex Pereira Ramos, Department of Medicine, University of Vassouras, Vassouras, Rio de Janeiro, Brazil; E-mail: alexramosmed@gmail.com

Abstract

Bladder cancer (BC) corresponds to approximately 95% of urothelial cell carcinomas or transitional cell carcinomas, making the disease the most common cancer of the urinary tract. The clinical presenta-tion of the disease is quite variable, and the onset of polaciria and dysuria may occur. Clinical reasoning that raises the suspicion of cancer in the early stages is one of the most effective ways to achieve an increase in patient survival^[1]. Epidemiologically, South America has one of the lowest mortality rates in the world, although some countries still have a very high and/or non-decreasing number of cases, such as Cuba and Brazil, which is a common milestone in developing countries. In this study, it is showed a young patient with late diagnosis of bladder cancer case report, rapidly evolving to post-renal acute kidney injury due to left ureter obstruction. He started with hematuria complaint, associated with left flank pain of intensity 7/10, abrupt onset during his work. Despite the classic symptomatology, there was a delay of six months for the diagnosis of the patient. There was a progressive and rapid deterioration of the clinical condition of the patient, having been associated with the rare subtype of the disease and the delay in the diagnosis of the patient. The depletion of the patient's health can occur very fast, even after the beginning of the symptomatology. Physicians in general should be attentive to the differential diagnosis of hematu-ria. Also, critical analysis of physicians when receiving complementary examinations from other co-workers should always be careful to avoid misunderstandings.

Introduction

Bladder cancer (BC) corresponds to approximately 95% of urothelial cell carcinomas or transi-tional cell carcinomas, making the disease the most common cancer of the urinary tract^[1,2]. BC is more common in males than in females (2.44:1)^[2-4], although the diagnosis in females usually occurs in more advanced stages. In Brazil, the estimative for each year of the biennium 2018-2019 is approximately 9,500 new cases in the South, where it occupies the seventh place of more incidental types of cancer (excluding non-melanoma skin tumors), the region with the highest incidence in the country^[3].

Smoking continues to be the most important risk factor in the carcinogenesis^[1-5], which explains the epi-demiological behavior of the disease over the years in the world. Other factors are also present in the prevalence of the disease, such as occupational factors [workers in the plastic industry, rubber; painters; hairdressers; exposure to pesticides; truck drivers (exposure to diesel exhaust gas)]^[4,6]. The morbidity of BC occurs commonly in the older age patients, the diagnosis is frequently made around the age of 70^[7]. Young patients (younger than 55 years) are responsible for only 8% of the cases^[8]. The clinical presenta-tion of the disease is quite variable^[7], and the onset of polaciria and dysuria may

Received date: March 27, 2019 Accepted date: May 1, 2019 Published date: May 8, 2019

Citation: Ramos, A.P., et al. Post-Renal Acute Kidney Injury after Ureteral Obstruction Due to Signet Ring Cell Adenocarcinoma of the Bladder. (2019) Intl J Cancer Oncol 6(1): 8-12.

Copyright: © 2019 Ramos, A.P. This is an Open access article distributed under the terms of Creative Commons Attribution 4.0 International License.

ommegaonline.org page no: 8



occur. Hematuria is the most common sign in bladder cancer, expressing macroscopically or microscopically, in large or small quantities, leading to a change in urine color to rosy tones or a characteristic red color^[4,7,9].

Although there is no standardized method of screening, most patients are diagnosed in an initial staging, non-invasive forms of the disease, which allows for a less aggressive therapeutic approach to the pa-tient^[10]. In patients at more advanced stages, when palliative care is necessary^[10], complications are expected, such as ureteral and urethral obstruction, leading to post-renal acute kidney injury^[1]. Clinical reasoning that raises the suspicion of cancer in the early stages is one of the most effective ways to achieve an increase in patient survival^[1]. Epidemiologically, South America has one of the lowest mor-tality rates in the world, although some countries still have a very high and/or non-decreasing number of cases, such as Cuba and Brazil^[1], which is a common milestone in developing countries.

In this study, it is showed a young patient with late diagnosis of bladder cancer case report, rapidly evolv-ing to post-renal acute kidney injury due to left ureter obstruction. During the progress of the disease, the tumor partially occluded the urethral ostium of the bladder, which also led to a dysfunctional function of the right kidney, vertiginously deteriorating the renal function of the patient. The aim of this study was to elucidate a case of late diagnosis bladder cancer, drawing attention to the possible consequences of de-layed effective therapy.

Methodology

This is a case report carried out at the University Hospital of Vassouras in May 2018. Its beginning occurred after a case discussion in the ward and after searching the literature on the subject through the Google Scholar, PubMED and Scielo, under the search descriptors "bladder cancer adenocarcinoma", "bladder cancer", "urinary bladder neoplasms". In this search, articles were accepted from any year of publication, as long as they were at indexed journals.

A field request was made in the teaching coordination of the University Hospital of Vassouras, and it was approved. The Patient's Free and Informed Consent Form was also collected, leaving a copy of the docu-ment with the patient. Data collection was performed between May and June.

Case Report

A 53-year-old male patient, truck driver, married, father of three, resident of the city of Rio de Janeiro (RJ), born in São Gonçalo (RJ). He started with hematuria complaint in December 2017, asso-ciated with left flank pain of intensity 7/10, abrupt onset during his work. He used ibuprofen in this epi-sode, with relative and momentary improvement of pain. The condition remained constant for two weeks, worsening hematuria on January 2018, when the patient wentto emergency care in a hospital in the city of Rio de Janeiro. There, he was given a prescription for PACO® 500mg / 300mg (1 tablet every 8 hours).

With the persistence of hematuria, he sought care on February 2018. On this occasion, it was asked for serum laboratory tests (Table 1), prostatic USG and urinary tract (Figures 1 and 2) and EAS. In Table 1, the hemogram and the leukogram

are only with the primordial data and/or with the ones with alteration. Table 1.

Table 1: Results of laboratory tests performed in the emergency on February 18, 2018

	Results	ReferenceValues*
Serumcreatinine	0,9 mg/dL	0,4 a 1,4 mg/dL
Urea	35 mg/dL	10 a 40 mg/dL
Sodium	139 mEq/L	136 a 145 mEq/L
Potassium	4,6 mEq/L	3,5 a 5,5 mEq/L
Glycemia	83 mg/dL	60 a 99 mg/dL
CBC (Hemoglobin e Hematocrit)	14,4 g/dL 41,6 %	14 a 18 g/dL 40 a 54%
Leukogram [Total: (%)Neutrophils, Bands, Lymphocytes e Monocytes]	6.270/mm³ 60%, 2%, 34%, 3%	5.000 a 10.000/mm ³ 55 a 67%, 3 a 5%, 25 a 33%, 4 a 12%
PSA Total	1,290 ng/dL	< 4,000 ng/dL

^{*:} values standardized by the laboratory.

In continuation of the diagnostic search, an Abdominal and Pelvic Ultrasonography was requested and performed on March 2018. The images obtained by the examination demonstrated an initial impairment in the left kidney (Image 1), which presented with normal size (111 x 64 x 58mm), regular surface, ho-mogeneous texture and with marked dilatation of the pielocalicial system. Figure 1, 2

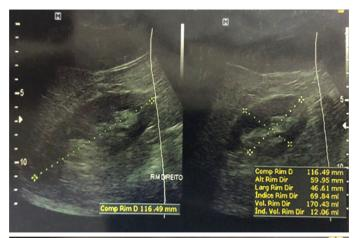

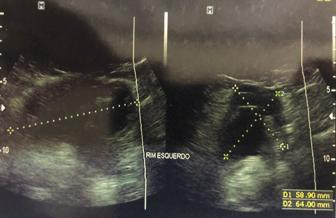

Figures 1& 2: Abdominal and Pelvic Ultrasonography. The upper image shows the right kidney; the last one, the left kidney.

Ramos, A.P., et al. page no: 9

Citation: Ramos, A.P., et al. Post-Renal Acute Kidney Injury after Ureteral Obstruction Due to Signet Ring Cell Adenocarcinoma of the Bladder. (2019) Intl J Cancer Oncol 6(1): 8-12.

In the ultrasound images of the prostate, the examining physician calculated the size of the gland erro-neously, as can be seen in figure 3.In the report, a diagnosis of prostatic disease was suggested, and another examination was indicated to confirm the hypothesis. Thus, a transurethral resection of the pros-tate was performed to collect samples of prostate cells. Figure 3.

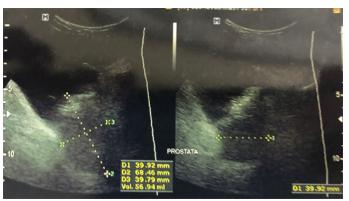

Figure 3: Image of the prostate and the wrong calculation made. An attached mass with greater echogenicity than the prostate can be seen at the upper pole of the organ, next to the organ, next to the bladder, with echogenicity similar to the bladder.

As expected, the sample came inconclusive for neoplasia on May 2018 leading to a new diagnostic search for the patient's complaints. Cystoscopy with a biopsy was then scheduled for August 2018, eight months after the first symptom of the disease reported by the patient.

However, at the end of May 2018, the patient was admitted to the university hospital emergency with complaint of oliguria, weakness for a week and inappetence two days ago. Laboratory tests (Table 2) show a worsening of the renal function of the patient and the electrolytes, and emergency dialysis was performed. After a detailed anamnesis done after clinical stabilization of the patient, the diagnosis of bladder cancer was suggested and a cystoscopy with biopsy was scheduled three days later. A tomography of the abdomen and pelvis was also requested. Table 2

Table 2: Results of laboratory tests performed in the emergency on May, 2018

	Results	ReferenceValues*
Serumcreatinine	13,7 mg/dL	0,4 a 1,4 mg/dL
Urea	189 mg/dL	10 a 40 mg/dL
Sodium	144 mEq/L	136 a 145 mEq/L
Potassium	5,8 mEq/L	3,5 a 5,5 mEq/L
Glycemia	98 mg/dL	60 a 99 mg/dL
CBC(Hemoglobin e Hematocrit)	11,1 g/dL 31,0 %	14 a 18 g/dL 40 a 54%
Leukogram [Total: (%)Neutrophils, Bands, Lymphocytes e Monocytes]	7.300/mm ³ 72%, 5%, 19%, 5%	5.000 a 10.000/mm ³ 55 a 67%, 3 a 5%, 25 a 33%, 4 a 12%

^{*:} values standardized by the laboratory.

As expected, the tomography image was suggestive of bladder mass, later confirmed as bladder adeno-carcinoma. The biopsy report was bladder adenocarcinoma, mucinous pattern,

with vacuolated cells suggesting "signet ring" cells, infiltrative in muscle layer. The tomography image shows a vegetative solid, poorly defined expansive lesion with irregular contour and contrast enhancement, located on the pelvic floor and the postero-lateral wall of the bladder, as seen in Figure 4.

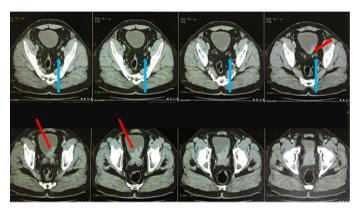

Figure 4: Tomography image shows an invasive masson the leftpostero-lateral wall of the bladder, infiltrating areas near the organ. Red arrows: infiltrative bladder tumor. Blue arrows: dilated left ureter.

It was possible to notice in the image that the tumor infiltrated the area of left ureter implantation in the bladder, which caused a dilation of the left ureter and, consequently, hydronephrosis. This explains the poor renal function of the patient, with elevated creatinine and urea.

In another tomographic section and with contrast, it is possible to see that the left kidney no longer shows filtration, and its function is completely compromised. The size of the organ is larger than the contralater-al one, with loss of the tomographic density of the parenchyma of the organ, as seen in Figure 5.

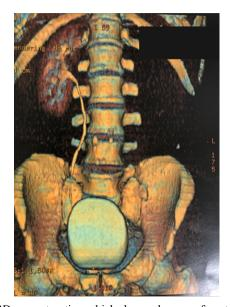

Figure 5: 3D reconstruction which shows absence of contrast impregnation by the left kidney and ureter.

After the patient's clinical condition stabilization and J-J stent implantation, the patient was referred to the National Cancer Institute (INCA) in Rio de Janeiro, his home city, for the necessary treatment and follow-up.

www.ommegaonline.org page no: 10



Discussion

There are two broad categories of bladder tumor: urothelial and non-urothelial. Although urothelial types are more common, about 90% of the cases, adenocarcinomas enter in non-urothelial type. Primary urinary Bladder Adenocarcinoma (PBA) corresponds to less than 2% of the total cases of bladder can-cers^[11,12]. Signet ring cell variant of mucinous adenocarcinoma (SRCC) of the urinary bladder is even rarer, which may correspond to only 2% to 43% of PBA^[13]. Unlike other bladder tumors, such as uro-thelial tumors, PBA tends to be diagnosed in later stages because of its more aggressive and rapidly inva-sive character^[13]. The majority of patients are over 70 years of age, and the presentation in younger patients is more rare^[14].

In this case, the patient is a young patient of 53 years with no clear risk factors for the pathology. Risk factors such as smoking and occupational exposure are known in the carcinogenesis of bladder tumors, although these factors are more commonly associated with the urothelial subtype^[5,9,14]. As a truck driver, the patient could fit as a risk group. Chronic urinary infections and parasitic infections in the bladder are known causes of bladder tumor of the non-urothelial subtype^[6,9]. Such factors were not recognized in the patient of the case report. Obstructions, metastatic invasion and metabolic changes are known conse-quences in the late diagnosis of cancers[13,14]. In bladder cancer, the diagnosis is generally given in early stages of the disease, since hematuria appears early in the cancer, common in all subtypes of the disease. Some possible complications in the late diagnosis of bladder cancer are ureter obstructions, metastatic invasion of the pelvic floor, obstruction of intestinal transit, among others.

The patient in this case report had an obstruction of the left ureter, leading to ipsilateral hydronephrosis, and, consequently, loss of renal function. Although catheter placement has been performed, the return of renal function from the left kidney is unlikely, and is therefore another serious consequence of late diag-nosis bladder cancer.Laboratory abnormalities of urea, creatinine, potassium and blood counts can be explained by the pathophysiology of the disease. The loss of renal function due to obstruction most likely caused increased urea, creatinine and potassium, which led to uremic symptoms in the patient. Thus, urgent dialysis was justified. Some events may explain the delay in the patient's diagnosis, such as the dubious presentation of the onset of hematuria. Although hematuria is the most important sign of bladder cancer, even more at later ages, it is usually painless. The presentation of a hematuria with pain is more sensitive to other types of diagnosis, such as urinary lithiasis^[10]. Once the initial medical care has been done at another service, it is impossible to determine the actual source of the pain. Hypothetically, hematuria of bladder cancer may have started along with the hematuria of a possible urinary lithiasis.

Anyway, the persistence of macroscopic hematuria after urinary lithiasis is uncommon, and a further cause of hematuria should be sought. Hematuria due to the concomitance of prostate cancer is not un-common, although other obstructive and irritating prostate symptoms are expected to occur if the bladder is invasive, which the patient did not have. The PSA dosage was also in conclusive to prostate cancer.

Another factor that did not help in the prognosis and

evolution of the disease was the misinterpretation of the pelvic ultrasound, which ratifies the need for a critical analysis of the physician when he has reports and images of complementary tests.

Conclusion

Adenocarcinoma is a rare type of bladder cancer, with the subtype signet ring cell adenocarci-noma even rarer. Despite having the same initial clinical presentation symptoms as the other types, it usually presents with a more aggressive and invasive disease, resistant to the standard treatments. It can be seen from this case report that the depletion of the patient's health can occur very fast from the begin-ning of the symptomatology, and physicians in general should be attentive to the differential diagnosis of hematuria. Also, critical analysis of physicians when receiving complementary examinations from other co-workers should always be careful, so as to avoid misunderstanding. Any delay in the treatment of the cancer patient, not only in bladder cancer, can be fatal.

References

- Antoni, S., Ferlay, J., Soerjomataram, I., et al. Bladder Cancer Incidence and Mortality: A Global Overview and Recent Trends. (2017) Eur Urol 71(1): 96-108.
 - PubMed | CrossRef | Others
- Instituto Nacional de Câncer José Alencar Gomes da Silva. Estimativa da incidência e mortalidade por câncer no Brasil 2018. (2017) 128(1): 48-49. PubMed | CrossRef | Others
- 3. Khan, R., Ibrahim, H., Tulpule, S., et al. Bladder cancer in a young patient: undiscovered risk factors. (2016) Oncol Lett 11(5): 3202-3204.
 - PubMed | CrossRef | Others Wein, A.J., Kavoussi, L.R., Novick, A.C. Campbell-Walsh
- Urology. Vol 3. 10th ed. (2012) Philadelphia, PA: Elsevier Saunders 2309-2506.
 - PubMed | CrossRef | Others
- Nomikos, M., Pappas, A., Kopaka, M-E., et al. Urothelial Carcinoma of the Urinary Bladder in Young Adults: Presentation, Clinical behavior and Outcome. (2011) Adv Urol 2011: 480738.
 - PubMed | CrossRef | Others
- 6. Ng, M., Freeman, M.K., Fleming, T.D. Smoking prevalence and cigarette consumption in 187 countries, 1980-2012. (2014) JAMA 311(2): 183–192.
 - PubMed | CrossRef | Others
- Sem, V., Bozkurt, O., Demir, O., et al. Clinical Behavior of Bladder Urothelial Carcinoma in Young Patients: A Single Center Experience. (2016) Scientifica 2016: 6792484.
 PubMed | CrossRef | Others
- 8. Telli, O., Sarici, H., Ozgur, B.C., et al. Urothelial cancer of bladder in young versus older adults: clinical and pathological characteristics and outcomes. (2014) Kaohsiung J Med Sci 30(9): 466-470.
 - PubMed | CrossRef | Others
- 9. Hardt, J., Gillitzer, R., Schneider, S., et al. Coping styles as predictors of survival time in bladder cancer. (2010) Health

Ramos, A.P., et al. page no: 11

Citation: Ramos, A.P., et al. Post-Renal Acute Kidney Injury after Ureteral Obstruction Due to Signet Ring Cell Adenocarcinoma of the Bladder. (2019) Intl J Cancer Oncol 6(1): 8-12.

2(5): 429-434. PubMed | CrossRef | Others

- Lopes, M., Nascimento, L.C., Zago, M.M.F. Paradox of life among survivors of bladder cancer and treatments. (2016) Rev Esc Enferm USP 50(2): 222-229. PubMed | CrossRef | Others
- Vasudevan, G., Bishnu, A., Singh, B.M.K., et al. Bladder Adenocarcinoma: A Persisting Diagnostic Dilemma. (2017)
 J Clin Diagn Res 11(3): ER01-ER04.
 PubMed | CrossRef | Others
- 12. Niedworok, C., Panitz, M., Szarvas, T., et al. Urachal Carcinoma of the Bladder: Impact of Clinical and Immunohistochemical Parameters on Prognosis. (2016) J Urol 195(6): 1690-1696.

PubMed | CrossRef | Others

- Holmang, S., Borghede, G., Johansson, S.L. Primary signet ring cell carcinoma of the bladder: a report on 10 cases. (1997) Scand J Urol Nephrol 31(2): 145-148.
 PubMed | CrossRef | Others
- 14. Shringarpure, S.S., Thachil, J.V., Raja, T., et al. A case of signet ring cell adenocarcinoma of the bladder with spontaneous urinary extravasation. (2011) Indian J Urol 27(3): 401–403.

PubMed | CrossRef | Others

Submit your manuscript to Ommega Publishers and we will help you at every step:

- We accept pre-submission inquiries
- Our selector tool helps you to find the most relevant journal
- We provide round the clock customer support
- Convenient online submission
- Thorough peer review
- · Inclusion in all major indexing services
- Maximum visibility for your research

Submit your manuscript at



https://www.ommegaonline.org/submit-manuscript

www.ommegaonline.org page no: 12